

# Iris melanoma

Author: Marianne Richter, Dipl ECVO



## Iris melanoma

### **Definitions:**

Iris melanoma: KP-HED; a neoplasm caused by malignant transformation of melanocytes in the iris. Occurs with a higher than normal incidence in the Labrador Retriever. Left untreated it may result in secondary glaucoma. Without a histological examination, an iris melanoma cannot be differentiated from a benign melanocytoma in every case. A distinction may become possible depending on the further development.



## Iris melanoma

#### **Guidelines:**

**Iris melanoma:** If there are typical "clinical" signs suspicious for iris melanoma (raised, black-brown lesion in the iris whose growth has been noted), at "18. Other": "Iris melanoma" is written (online: is used) and the box "affected" is ticked.

If a non-raised pigmentation is noticed for the first time, and no information about an increase in size is available, at "18. Other": "Iris melanoma" is written (online: is used) and the box "suspicious" is ticked and re-examination in 6-12 months required; If not progressive, tick "not affected" and write in "descriptive comments": "Pigmented lesion on the iris – to be observed".

If the lesion is progressive, tick "affected".



If there are typical "clinical" signs suspicious for iris melanoma (raised, black-brown lesion in the iris whose growth has been noted), at "18. Other": "Iris melanoma" is written (online: is used) and the box "affected" is ticked.

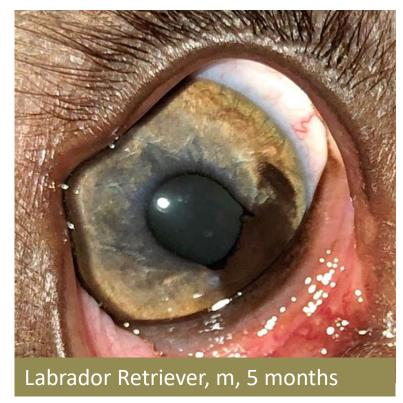

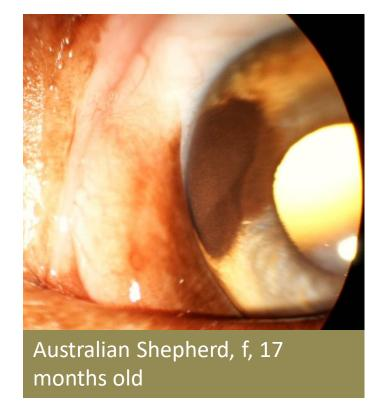

Slide: Johannes Thal Marianne Richter, Dipl ECVO

Slide: Birgit Lohmann

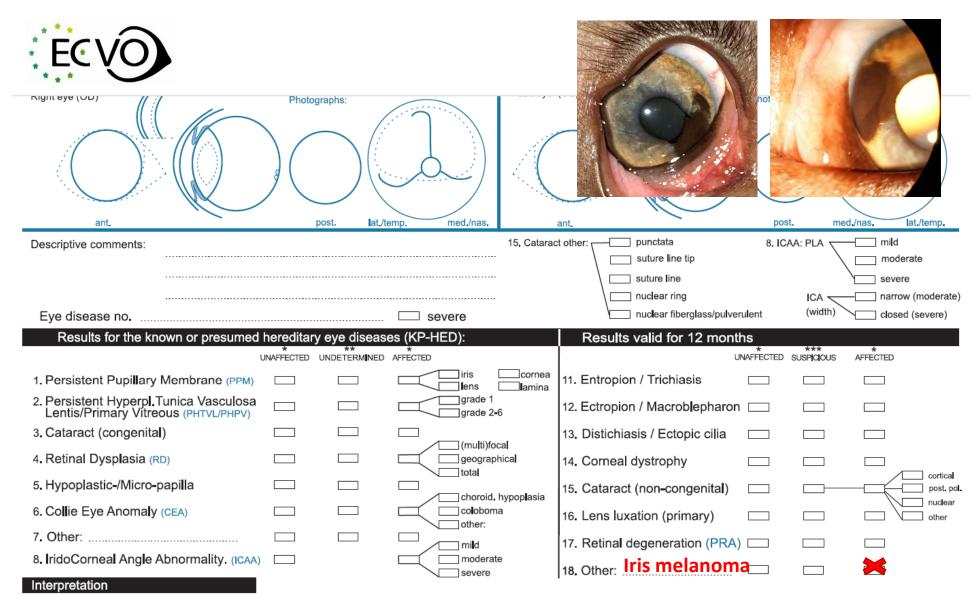

- \* "Unaffected" signifies that there is no clinical evidence of the known or presumed hereditary eye diseases (KP-HED) specified, whereas "affected" signifies that there is such evidence.
- \*\* The animal displays clinical features that could possibly fit the KP-HED mentioned, but the changes are inconclusive.
- \*\*\* The animal displays minor, but specific clinical signs of the KP-HED mentioned. Further development will confirm the diagnosis. Reexamination in ......months.



If a non-raised pigmentation is <u>noticed for the first time</u>, and <u>no information</u> about an increase in size is available, at "18. Other": "Iris melanoma" is written (online: is used) and the box "suspicious" is ticked and re-examination in 6-12 months required; If not progressive, tick "not affected" and write in "descriptive comments": "Pigmented lesion on the iris – **to be observed**". If the lesion is progressive, tick "affected".

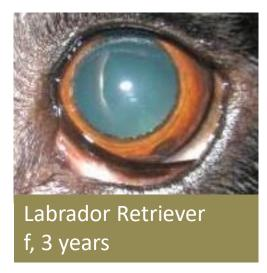

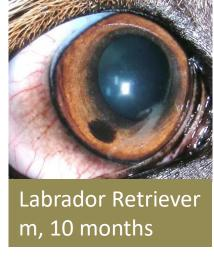

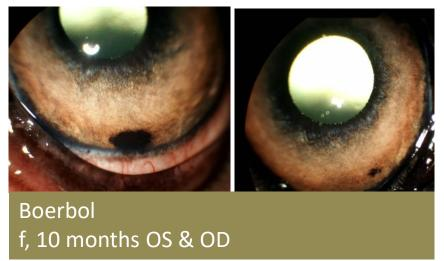

Slides: Birgit Lohmann

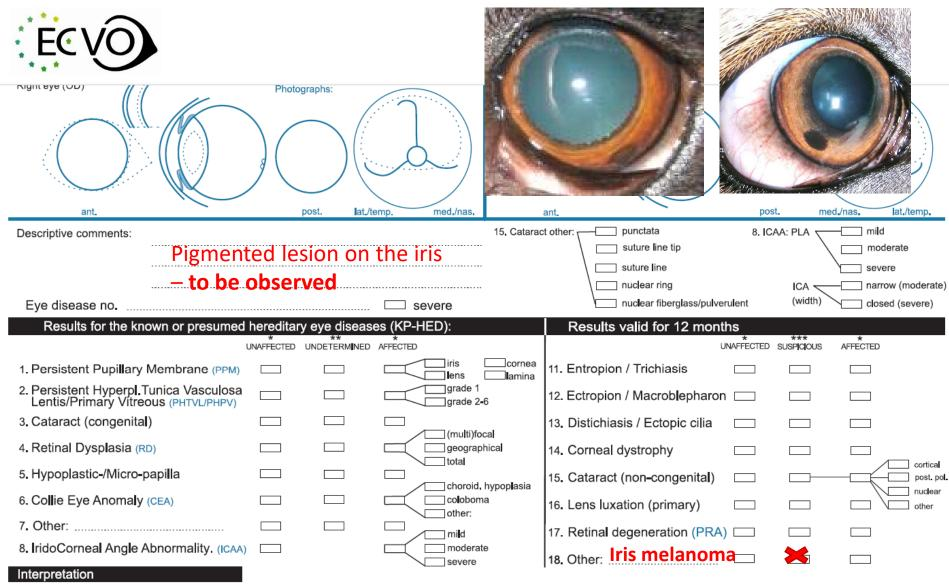

- \* "Unaffected" signifies that there is no clinical evidence of the known or presumed hereditary eye diseases (KP-HED) specified, whereas "affected" signifies that there is such evidence.
- \*\* The animal displays clinical features that could possibly fit the KP-HED mentioned, but the changes are inconclusive.
- \*\*\* The animal displays minor, but specific clinical signs of the KP-HED mentioned. Further development will confirm the diagnosis. Reexamination in ......months.



If a non-raised pigmentation is <u>noticed for the first time</u>, and <u>no information</u> about an increase in size is available, at "18. Other": "Iris melanoma" is written (online: is used) and the box "suspicious" is ticked and reexamination in 6-12 months required; If not progressive, tick "not affected" and write in "descriptive comments": "Pigmented lesion on the iris – **to be observed**". If the lesion is progressive, tick "affected".

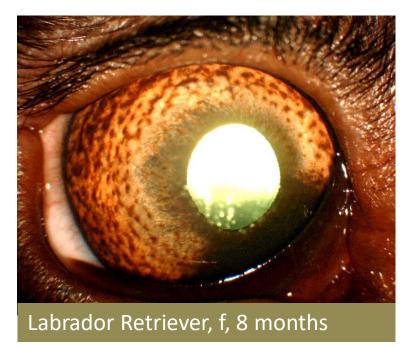

Slides: Birgit Lohmann

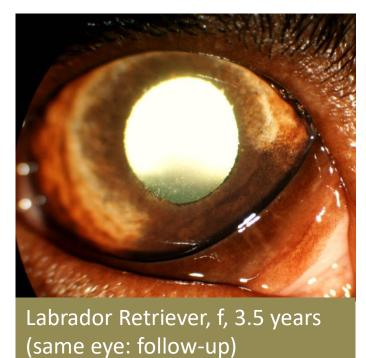

Marianne Richter, Dipl ECVO

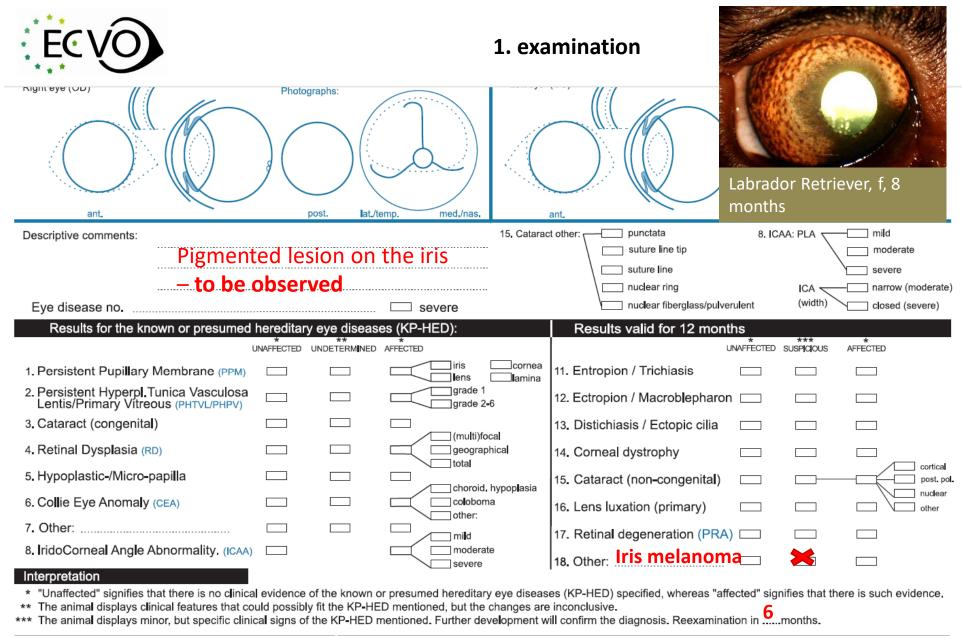

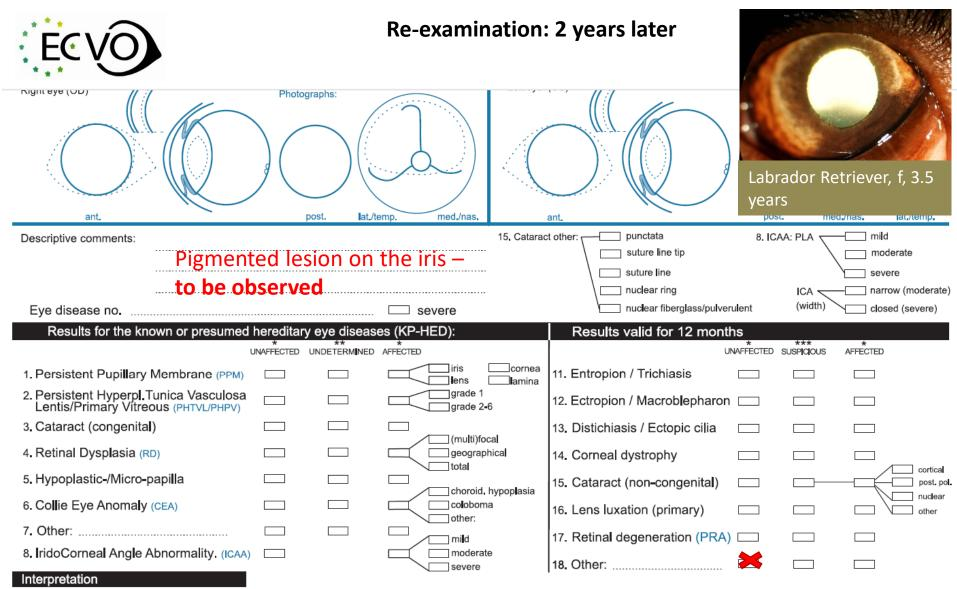

- \* "Unaffected" signifies that there is no clinical evidence of the known or presumed hereditary eye diseases (KP-HED) specified, whereas "affected" signifies that there is such evidence.
- \*\* The animal displays clinical features that could possibly fit the KP-HED mentioned, but the changes are inconclusive.
- \*\*\* The animal displays minor, but specific clinical signs of the KP-HED mentioned. Further development will confirm the diagnosis. Reexamination in ......months.